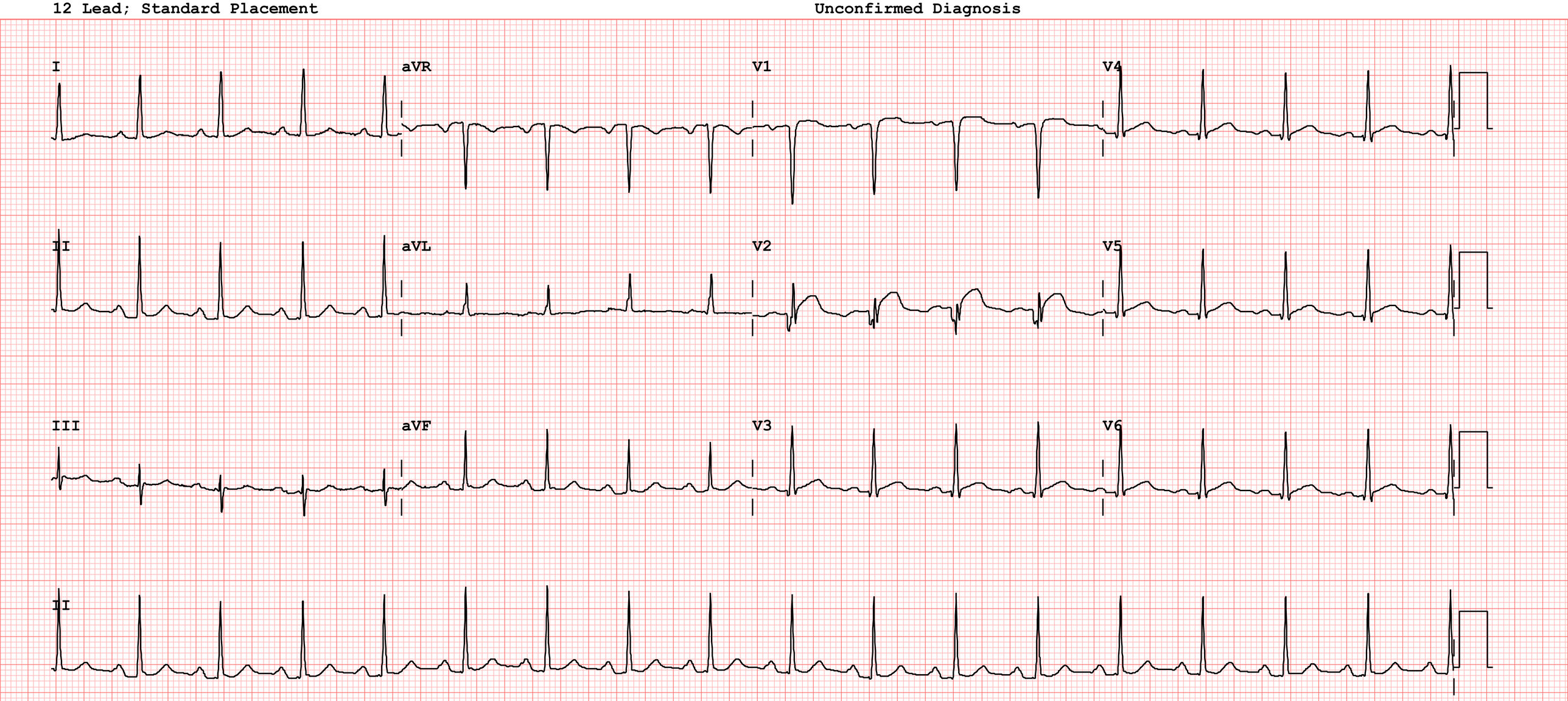
KASAM PRAMEELA 05/04/2021 11:29:55

66 Years Female SRINIVASA HEART CENTRE,HNK,WGL.

Rate	103	. SINUS TACHYCARDIA.....rate> 99
RR	583	. PROBABLE ANTEROSEPTAL INFARCT, RECENT.....Q, ST>0.15mV, T neg, V1-V2
PR	160	. LATERAL LEADS ARE ALSO INVOLVED.....lat Q or ST-T abnormalities
QRSD	86	
QT	310	
QTcB	406	
QTcF	371	
--AXIS--		
P	40	
QRS	30	
T	56	

- ABNORMAL ECG -

12 Lead; Standard Placement Unconfirmed Diagnosis



Device: Speed: 25 mm/sec Limb: 10 mm/mV Chest: 10.0 mm/mV F 60~ 0.15-150 Hz 100B CL P?